

A case report on nasolabial cyst

Sunder Goyal¹, Jayvardhan Sharma², Nidhi Sharma³

¹Department of Surgery, Kalpana Chawla Govt Medical College, Karnal, Haryana, India. ²Department of Ear Nose Throat (ENT), Kalpana Chawla Govt Medical College, Karnal, Haryana, India. ³Department of Paediatrics, Kalpana Chawla Govt Medical College, Karnal, Haryana, India.

Received March 1, 2014; Revised July 08, 2014; Accepted July 08, 2014; Published Online July 14, 2014

Case Report

Abstract

The nasolabial cyst (NC) is an uncommon clinical entity and is generally unilateral. It is benign in nature and is embryonic in origin and only one case with malignancy has been reported. It is located in the nasolabial folds. Most of time it is an asymptomatic deformity of face and rarely can result in nasal obstruction if it is bilateral. Its diagnosis is clinical and treatment is surgical excision. A 16 years brown female patient presented with bulging in left nasolabial region. She was treated with transnasal endoscopic marsupialization (TEM) surgery.

Keywords: Nasolabial Cyst; Embryonic; Nasolabial Fold

Introduction

This embryonic, non-odontogenic, asymptomatic cyst was described first by ZUCKERKANDL in 1882.¹ The nasoalveolar or nasolabial cyst (NC) is a rare benign lesion which is located in nasolabial folds at anteroinferior of the piriform rim of nasal cavity comprising approximately 0.6% of all jaw cysts.² Mostly it is unilateral (90% of the cases) and in remaining 10% cases it can be bilateral.³ It mainly affects black race female between the 4th and 5th decades of life. The most suitable name is nasolabial cyst which was coined by Rao.⁴ Although other synonymous names are nasoalveolar cyst, KLESTADT cyst, nasal wing cyst and congenital mucoid cyst of the nasal edge. We present a 16 years female with NC which is a rare benign cystic facial clinical entity.

Case Report

A 16-year-old girl presented with swelling and elevation of the left nasolabial region. Clinically, there was a flattened upper lip with blurry nasolabialis sulcus. On palpation, a soft, cystic mass was palpable. It was extending from the buccal area up to the floor of the nose. The lesion measured about 20 \times 15 mm. Patient complained epiphora due to

Corresponding author: Sunder Goyal; Department of Surgery, Kalpana Chawla Govt Medical College, Karnal, Haryana, India.

Cite this article as:

Goyal S, Sharma J, Sharma N. A case report on nasolabial cyst. *Int J Cancer Ther Oncol* 2014; **2**(3):020311. **DOI:** 10.14319/ijcto.0203.11

pressure on nasolacrimal duct. Computerized tomography (CT) face showed an ovoid, well-circumscribed, extra-bony lesion lateral to the piriform aperture at the alar base. A clinical diagnosis of nasolabial cyst was made (**Figure 1**). Transnasal Endoscopic marsupialization (TEM) of cyst was done. Under endoscopic guidance, an incision was made along the anterior border of the protruding cyst. The roof of the cyst wall and the nasal mucosa above it were excised. The opening of the cyst was widely widened and the cyst mucosal lining was dissected and excised completely. Meanwhile, the edges of the nasal mucosa and the cyst lining were trimmed. Loose nasal packing was done. The postoperative course was uneventful and there was no lesion recurrence up to three months of follow-up.

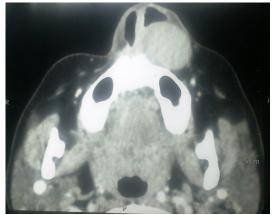

FIG. 1: Computed tomography showing nasolabial cyst.

Discussion

NC is a rare clinical entity and its incidence is about of 0.7% of all maxillofacial cysts and 2.5% of non-odontogenic cysts. In one study, the prevalence of NC was 0.29% (8 cases) in relation to the overall sample and 2.43% among all cysts. Commonly females in 4th and 5th decades and of East-Asian origin are affected.² Male to female incidence ratios ranges from 2.7:1 to 3.7:1.⁵ The duration of evolution ranged from six to 18 months.⁶ Exposure to trauma accelerates the formation of the cyst.⁷ In 90% cases cysts are unilateral (as shown in our case) and can rarely present as bilateral cyst.^{1,3} Vasconcelos *et al.* ⁸ report only one bilateral case (6.6%) among 15 NC in total. The same range is reported by Yuen *et al.*⁹

In spite of developmental in origin, all patients were in the 4th and 5th decade in chao *et al.*¹⁰ series of 23 patients, in Zahirrudin *et al.*¹¹ series mean age was 43.2 years, in Yuen *et al.*⁹ series of 18 patients the mean age was 41 years, whereasAbou-Elhamd¹² reported a case from Saudi Arabia of 38 years old while Jihan A. Al Maddah ⁵ reported a 36 years old patient. Our patient was 16 years old girl. The cysts can affect at any age but are extremely rare in patients younger than 10 year.

It is a non-odontogenic, embryogenic cyst with unclear theory of origin.⁶ There are two suggested theories relating to its origin. The first theory as Klestadt in 1913 suggested that after the fusion of maxillary and nasal (median and lateral) process, epithelial tissue gets entrapped and may result in origin of NC.13 According to this theory, the NC is a fissural or inclusion cyst. However, Klestadt's theory is not sufficiently documented. According to the second theory, which was proposed by Bruggermann in 1920¹⁴ the NC originate from embryologic remnants of the nasolacrimal duct as cavity of NC is lined by the pseudostratified columnar epithelium which also lines the nasolacrimal duct. So, this theory is histologically supported. This theory may need some revision, due to the finding of apocrine secretion along the surface of the nasolabial cyst.15 Thus investigations and further revisions may be required due to these doubts.¹⁶

On clinical examination, mostly there is a soft, cystic, painless, round to oval, fluctuant swelling under the medial end of the nasolabial fold. Usually, the cyst is located underneath the alanasi and extends laterally into the cheek, medially into the floor of the nasal cavity, and anteriorly into the lip and mucobuccal vestibule. The lesion is best examined by simultaneous bimanual palpation from the labial sulcus and the nasal floor, respectively. If lacrimal drainage is obstructed by the cyst, concomitant dacryocystitis and/or symptomatic epiphora (watery eye) may develop (as in our case) which is mostly common with bilateral cysts. Usually NC does not cause any displacement of the teeth. However, few cases have been reported.^{15, 17} In 50% cases, cyst may get infected.² Due to cyst infection, the cyst can burst open into the oral cavity and /or to the nasal vestibule.¹ If cyst gets infected it has to be differentiated from dentoalveolar abscess and it can be easily done by palpating the affected tooth. Apart from the periapical abscess, the differential diagnosis should include periodontal abscess, infected dentigerous cyst and nasolabial furuncle. If there is no history of trauma, then traumatic causes of cyst can be ruled out. Similarly, with the help of history and histopathological features, non-odontogenic origin cysts, such as epidermal cyst can be differentiated from NC. NC should be differentiated from Globulomaxillary and nasopalatine duct cysts; however, both of these are intraosseous lesions.¹⁵

Lesions that mimic the same clinical appearance when located in the upper lip include tumors of oral squamous epithelium, salivary gland origin (such as pleomorphic adenoma, canalicular adenoma, mucopeidermoid carcinoma, adenoid cystic carcinoma and polymorphous low-grade adenocarcinoma) as well as those from other soft tissues as muscles (leiomyoma), neural (Schwannoma), vascular (hemangioma), should be differentiated from NC.¹⁸ Benign NC does not perforate alveolar bone which is quiet common with malignant tumors. Biopsy and histological examination should be done for final diagnosis. Marcoviceanu *et al.* while describing a rare case of bilateral NC involvement included Melkerson – Rosenthal syndrome (MRS) in differential diagnosis.¹⁹

As NC is limited to soft tissues only and does not involve bone, plain periapical or occlusal X-Ray films are of little value. A subtle radiolucent halo may be seen in the area of the maxillary incisor apices.²⁰ Computerized Tomography (CT) is considered essential for the presurgical estimation of lesion extent and limitation. On an axial CT scan, a nasolabial cyst will appear as an ovoid, well-circumscribed, extra-bony lesion lateral to the piriform aperture at the alar base.^{20, 21, 22} In addition to CT, Magnetic Resonance Imaging (MRI) is also helpful.²¹ In the past when CT was not available, to determine the exact boundaries of cyst, X-Rays were taken after injecting a contrast solution in the cyst. But injection can result in infection.²³

Histopathologically cyst is lined with various types of epithelial tissue ranging from stratified squamous, pseudostratified columnar, cuboid to ciliated epithelium. Epithelial cells is associated with numerous goblet cells with mucus filled cytoplasm.¹⁷ The cyst wall is undistinguishable layer of connective tissue and the supporting connective tissue may include adjacent skeletal muscles, nerve bundles, vascular tissue, cartilage or minor mucous glands.³ Most often, the contents of the cyst consist of thin mucoid or straw-colored serous fluid, but when secondarily infected, purulent material can dominate.²⁰ Electron microscopy reveals structure finding similar to lacrimal duct system which is made up of cuboidal basal layer and columnal luminal cells with goblet (mucous) cells. Yet, immunohistological examination may be useful.² Only in one case carcinoma of nasolabial cyst has been reported in literature.²⁴ Final diagnosis of the lesion can be made by clinical, radiological and histopathological examination.

Intraoral sublabial surgical excision is treatment of choice.^{9,} ^{18, 22, 25} The surgical enucleation of the NC is essential to get tissue for histopathological examination and final diagnosis and addition advantage is no recurrence. Enucleation can be performed with local or general anesthesia. Denker incision (intra-oral incision, sublabial next to the incisive fossa) is ideal for total surgical excision. Laceration of mucosa of nasal floor should be avoided. Rarely, if there is the perforation of the floor of the nose then it can be sutured perfectly. Other methods of treatment are needle aspiration, sclerosing agent, incision and drainage, cautery and marsupialization. There is high chance of recurrence with these procedures.⁹

Recently, endoscopic transnasal marsupialization (TEM) is being used for treatment of NC. With the help of nasoendoscope, cyst roof is excised and mucous is sucked and after complete cyst marsupialization, an air-containing sinus develops in floor of nose. Su *et al.*²⁶ primarily applied TEM in 16 patients. Recurrence was in one case in a period in-between 16 months follow up. Chao *et al.*¹¹ treated 34 patients of NC with TEM technique and reported no recurrence.

Endoscopic approach is simple, takes less operative time and there is minimum blood loss. It is cost effective compared to sublabial approach because hospitalization is short, shorter duration of surgery and significantly lower incidence of postoperative complications such as facial swelling, numbness, andtoothache.^{10, 27} In the present case endoscopic approach was used to excise the cyst with widened cyst incision to prevent recurrence. Postoperative period was uneventful, and no recurrence for 3 months follows up.

Major disadvantage of TEM is creation of air-containing sinus which may be seat of repeated inflammation with slight increased chances of recurrence. Other complication is change in tone and voice color due to air-containing sinus (new intranasal cavity).²⁸

TEM is treatment of choice in patients who are not medically fit for extensive surgery. TEM is also useful for recurrent NC.²⁹ Recurrence of the cyst is rare and the prognosis is very good.³⁰

Conclusion

The initial diagnosis and treatment is usually made in early stages because the lesion causes cosmetic problems. The diagnosis of the lesion can be made clinically, radiologically and through biopsy. Endoscopic approach with the use of debridor is a simple, cost effective, with almost no postoperative complications. With the use of angled telescopes complete excision is possible.

Conflict of interest

The authors declare that they have no conflicts of interest. The authors alone are responsible for the content and writing of the paper.

References

- Allard RH. Nasolabial cyst. Review of the literature and report of 7 cases. *Int J Oral Surg* 1982; 11:351-9.
- Toribio Y, Roehrl MH. The nasolabial cyst: a non odontogenic oral cyst related to nasolacrimal duct epithelium. *Arch Pathol Lab Med* 2011; 135: 1499-503.
- Enoki AM, Pizarro GU, Morais MS, *et al.* Nasolabial bilateral cyst as cause of the nasal obstruction: Case report and literature review. *Int Arch Otorhinolaryngol* 2012; 16:121-5.
- Rao RV. Nasolabial cyst. J Laryngol Otol 1955; 69: 352-4.
- Jihan AM. Nasolabial cyst: Case Report. PAN Arab Journal of Rhinology 2013; 3(1).
- Lopes-Rocha R, DornelaVerli F, Lages Lima N, *et al.* Nasolabial cyst: 18.5 year experience in a pathology laboratory. *Minerva Stomatol* 2011; 60:567-72.
- Nixdorf DR, Peters E, Lung KE. Clinical presentation and differential diagnosis of nasolabial cyst. J Can Dent Assoc 2003; 69:146–9.
- Vasconcelos RF, Souza PE, Mesquita RA. Retrospective analysis of 15 cases of nasolabial cyst. *Quintessence Int* 1999; 30:629-32.
- Yuen HW, Julian CY, Samuel CL. Nasolabial cysts: clinical features, diagnosis, and treatment. *Br J Oral Maxillofac Surg* 2007; 45:293-7.
- Chao WC, Huang CC, Chang PH, *et al.* Management of nasolabial cysts by transnasalendo-scopic marsupialization. *Arch Otolaryngol Head Neck Surg* 2009; 135:932-5.
- 11. Zahirrudin Z, Gendeh B, Tan G, *et al.* Nasolabial cyst: Presentation and management. *The Internet journal of otorhinolaryngology* 2009; 9.
- 12. Abou-Elhamd KA. A case of Nasolabial cyst with CT and MRI features. *The Internet Journal of Oto-rhinolaryngology* 2009; **9**:1-5.
- 13. Klestadt W. Geschtsspaltenzystew. *BerlKlin Wochenschr* 1913; **50**: 1683-5.

- Brüggemann A. Zysten als Folge von Entwicklungsstorungen im Naseneingang. Arch Laryngol Rhinol 1920; 33:101-5.
- 15. Parwani R, Parwani S, Wanjari S. Diagnosis and management of bilateral nasolabial cysts. *J Oral Maxillofac Pathol* 2013; **17**:443-6.
- López-Ríos F, Lassaletta-Atienza L, Domingo-Carrasco C, Martinez-Tello FJ. Nasolabialcyst: report of a case with extensive apocrine change. *Oral Surg Oral Med Oral Pathol Oral Radiol Endod* 1997; 84:404-6.
- Cohen MA, Hertanzu Y. Huge growth potential of the nasolabial cyst. *Oral Surg Oral Med Oral Pathol* 1985; 59:441-5.
- Libório TN, Capuano AC, Mantesso A, *et al.* Asymptomatic Expansile lesion in the nasolabial region of a 10-year-old child. *Oral Surg Oral Med Oral Pathol Oral Radiol Endod* 2009; 107:313-7.
- Marcoviceanu MP, Metzger MC, Deppe H, *et al.* Report of rare bilateral nasolabial cysts. *J Cranio-maxillofac Surg* 2009; 37:83-6.
- 20. Perez AJ, Castle JT. Nasolabial Cyst. *Head Neck Pathol* 2013; **7**: 155-8.
- 21. Sumer AP, Celenk P, Sumer M, *et al.* Nasolabial cyst: case report with CT and MRI findings. *Oral Surg Oral Med Oral Pathol Oral Radiol Endod* 2010; **109**:e92-4.

- Boffano P, Gallesio C, Campisi P, Roccia F. Diagnosis and surgical treatment of a nasolabial cyst. J Craniofac Surg 2011; 22:1946-8.
- 23. Patil K, Mahima VG, Divya A. Klestadt's cyst: a rarity. *Indian J Dent Res* 2007; **18**:23-6.
- 24. Egervary G, Csiba A. Bilateral nasolabial cyst. *Dent Dig* 1969; **75**:504-7.
- Choi JH, Cho JH, Kang HJ, *et al.* Nasolabial cyst: a retrospective analysis of 18 cases. *Ear Nose Throat J* 2002; 81:94-6.
- Su CY, Chien CY, Hwang CF. A new transnasal approach to endoscopic marsupialization of the nasolabial cyst. *Laryngoscope* 1999; 109:1116-8.
- Ozer S, Cabbarzade C, Oğretmenoğlu O. A new transnasal approach to nasolabial cyst: endoscopic excision of nasolabial cyst. *J Craniofac Surg* 2013; 24:1748-9.
- Matiakis A, Papadimas C, Tzerbos F. Nasolabial Cyst: a Case and Literature Review. *Acta stomatol Croat* 2013; 47:342-7.
- Imre A, Pinar E, Calli C, Oncel S. Endonasal endoscopic approach for recurrent nasolabial cyst. J Craniofac Surg 2012; 23:e438-40.
- Graamans K, van Zanten ME. Nasolabial cysts: diagnosis mainly based on topography? *Rhinology* 1983; 21:239-49.